

MEDICAL QUIZ

Medical Quiz: A 22-year-old man CT

Sakuntala Devi Gampa*

Gitam Medical Collage, Gandhi Nagar, Rushikonda, Visakhapatnam, Andhra Pradesh, India

What is the diagnosis?

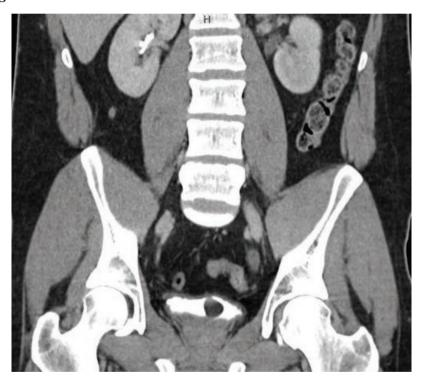

A 22-year-old man presents to emergency department with a c/o of acute onset left flank pain for the last 24 hours. No h/o chills , rigors or recent trauma. Normal bowel movements. Lab. Reports normal. CT contrast performed with the results shown in the slide.

*Corresponding author: Dr. Sakuntala Devi Gampa, Gitam Medical Collage, Gandhi Nagar, Rushikonda, Visakhapatnam-530045, Andhra Pradesh, India. Email: drsakuntaladevig@gmail.com

Citation: Sakuntala Devi G. Medical Quiz: A 22-year-old man CT. J Med Sci Res. 2019; 7(4):128.

Answer for the Medical Quiz: Left ureterocele.