

Prof. Kakarla Subbarao



**REVIEW ARTICLE** 

# Paget disease of skeleton - Pictorial essay

Prof. Kakarla Subbarao<sup>1,\*</sup>

<sup>1</sup> Chairman, KIMS Foundation and Research Centre, Minister Road, Secunderabad - 500003, AP, India

#### Abstract

Paget disease involving the skeleton is considered to be rare in India. It may involve any part of the skeleton from head to toe. Conventional radiology is the best mode of investigation depending upon the bone involved the usual symptoms include pain, swelling and deformity. Radiological features and complications are universal as in other countries. Bone scintigraphy is the final word to determine whether Paget is monostotic or polyostotic. A viral theory has been proposed but no exact etiology is established so far.

Keywords: Paget disease; Skeleton; Pictorial essay

\*Corresponding author: Prof. Kakarla Subbarao, MS, D. Sc. (HON), FRCR, FACR, FICP, FSASMA, FCCP, FICR, FCGP, Chairman, KIMS Foundation and Research Centre, Minister Road, Secunderabad -500003, AP, India. Email: subbaraokakarla25@gmail.com

*Received* 17 October 2013; *Revised* 14 December 2013; *Accepted* 21 December 2013

**Citation:** Kakarla Subbarao (2014) Paget disease of skeleton – Pictorial essay. J Med Sci Res 2(1): 34-40. DOI: http://dx.doi. org/10.17727/JMSR.2014/2-007

 ${\bf Copyright:} @$  2013 KIMS Foundation and Research Centre. All Rights Reserved.

#### Introduction

Sir James Paget (1814-1899) had eminently described Paget disease of bone and also Paget diseases of the nipple. He presented a paper to Royal Medico Chirurgical Society on 14 November 1878 on a form of chronic inflammation of bones" and said that is osteitis deformans. It is a chronic disease of skeleton, in people of Anglo-Saxon descent who live in certain geographic areas such as UK, USA, Australia, New Zealand and Western Europe and is not common in Scandinavia, China, Japan and India.

#### Historical background in India

In India, Vyagreswarudu C has published for the first time, "a case report" on Paget disease in Indian Journal of Surgery 15:239, 1953. Doctors Ramamurthi and Viswanathan, (1957) has published a case on Paget of Axis of Vertebra. Bharadwaj has published monostotic Paget disease of bone in Indian Journal of Medical Association (1964). Donaldson JR, Bond WM et al., have published on 'Paget disease of bone" in Indian Journal of Surgery (1969). Shanmuga Sundaram TK has published an article on Paget disease in Indian Journal of Orthopedic surgery (1970). Subramanian MV, Subbarao K et al. have published on "Paget disease of bone" in Indian Journal of Radiology (1972). Krishna Murthy K, Mansharamani GG et al. have published on "Paget disease (case report)" in Indian Journal of Medical Sciences (1972). Gupta BB, Lamba GS, et al. have published on "Paget disease of bone" in Indian Journal of Radiology (1974). Ranga Chari P et al. have published on "Paget disease of bone" in Indian Journal of Orthopedics (1975). Pant HC, Sharma SP et al. have published on "osteogenic sarcoma (Paget)" in Indian Medical Gazette (1978). Mohan V has published on "Paget disease of bone in India", The Clinician (1980). Kundu J has published on "monostotic Paget disease of tibia" in Indian Journal of Radiology & Imaging (1985). Virendra Mohan, Gupta SK et al. have published on "Paget disease of bone" in Indian Journal of Radiology and Imaging (1986). Shah HR, Patwa PC et al. have published on Paget disease of calcaneum (Letter to Editor) in Indian Journal of Radiology and Imaging (1994). Subbarao Kakarla has published on "Paget disease" in CME Proceedings of Medwin Hospitals, Hyderabad (1994).

Hence, Paget disease of the skeleton is rare in India. During 12 years (1986-98), 78 cases of Paget were seen at Nizam's Institute of Medical Sciences (NIMS), Hyderabad.

## Etiology

About 40-50% of persons with the inherited version of Paget disease had a protein involved in regulating osteoclast functioning, called p62. About 10-15% of persons that develop the disease without any family history also have a mutation in the SQSTM1 gene. Etiological factors include racial, geographical, climatic, viral and hereditary.

Paget disease can affect any bone from head to toe. It is often encountered in axial skeleton and long bones. It may be monostotic or polyostotic. It can affect the entire bone or a part of the bone.

#### Pathophysiology

Three phases of Paget disease have been described. One lytic, two mixed lytic and sclerotic and three completely sclerotic. In the lytic phase, the normal bone is replaced by osteoclasts and bone turnover rates increased by 20 times of normal. In the second phase, besides lytic areas new bone formation occurs from osteoblasts. The sclerotic bone is abnormally laid down with heavy collegan formation. Fibers are displayed in a haphazard way rather than linearly as occurs in normal bone. A high degree of bone turnover occurs due to the osteoclastic and osteoblastic activities. Paget called this process as "metabolic madness". In the third phase, bone formation dominates in a disorganized pattern. This new bone is weaker than normal bone. There is infiltration of excessive fibrous connected tissue with blood vessels extending into the bone marrow.

"The structure appears to have been almost entirely removed & laid down afresh in a different plane and in a different layer mould" stated Paget.

#### Laboratory findings

Alkaline phosphotase in the blood is increased. However, calcium, phosphate and amino transferees are normal. Serum and urinary hydroxyproline is increased. The markers of bone turnover in urine namely "Deoxypyridinoline" are increased.

Clinically, it may present as pain or swelling or deformity depending upon the bone involved. When it involves the vertebra, it may compress the spinal cord and neurological symptoms may appear. Most of the time Paget disease involving the bone is asymptomatic in early stages and is found incidentally on a radiograph taken for some other reasons.

## **Radiological findings**

Radiological and imaging investigations include conventional radiography, C.T., M.R.I. and radionuclear studies. Radiographic changes are noted in all three phases and are parallel to pathological findings. The lytic phase in the skull is named as "osteoporosis circumscripta" (Figure 1ab).

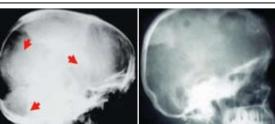

**Figure 1a:** Paget- lateral skull – lucent areas are called areas of "osteoporosis circumscripta".

**Figure 1b:** Paget – lateral skull - osteoporosis circumscripta.

The lucent areas are of "geographical pattern" with "cotton wool" appearance. Enlargement of involved bone is characteristic.

In the sclerotic phase, diffuse widening of the diploic space with thickening of the outer and inner tables of the skull is noted (Figure 2ab).

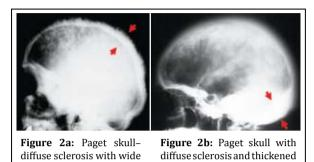

The facial, nasal bones, maxilla and mandible are involved with sclerosis and expansion.

occiput extending to the base.

diploic space.

In the clavicles also the lytic phase is lucent and pathological fracture may occur. In the sclerotic phase, expansion of the clavicle occurs and the process may extend to either end of the clavicle (Figure 3a).

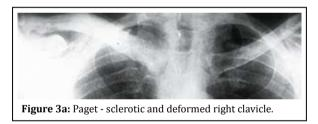

In the scapula and long bones of the upper extremity all the three phases may be noted (Figure 3b).

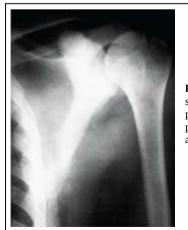

Figure 3b: Paget scapula - sclerotic phase- note the process extends to the articular end.

Whatever the phase may be, the process extends to one end of the long bones. Similar changes occur in the bones of the hands (Figure 3cd).

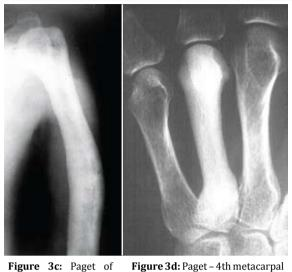

 Figure 3c:
 Paget of
 Figure 3d: Paget – 4th metacarpal

 humerus.
 Sclerosis
 – sclerotic phase.

 and lateral bowing is
 noted.

In the axial skeleton, in the lytic phase, compression fracture of the vertebra may be noted (Figure 4a).

In the mixed phase, a picture frame appearance has been descried with a sclerotic outer border and lucent matrix of the vertebra (Figure 4b).

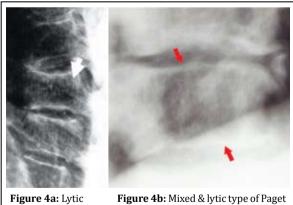

type of Paget. Notice the body is larger (arrow).

**Figure 4b:** Mixed & lytic type of Paget involving the vertebra.

The vertebra is larger and may show characteristic "Picture Frame Appearance" (Figure 4c).

In the sclerotic phase, an ivory type of vertebrae is noted (Figure 4d).

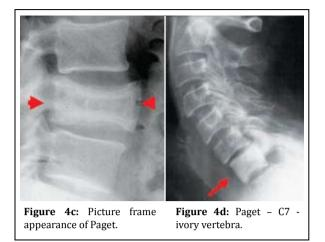

In all the phases the bones are expanded. Similar changes occur in the sacrum and coccyx. In the pelvis, the iliopectenial line is characteristically involved. Other changes are the same in iliac wings, acetabulae, pubic bones and ischia (Figure 5).

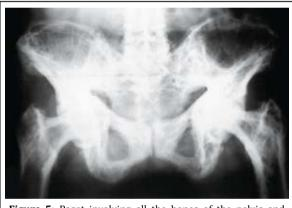

**Figure 5:** Paget involving all the bones of the pelvis and proximal femora.

In the lower extremities, in the lytic phase a blade of grass appearance has been described. This is more often seen in the femur and tibia (Figure 6ab).

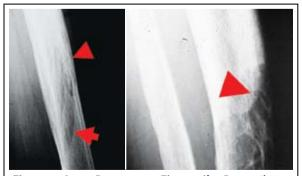

**Figure 6a:** Paget femoral shaft - "Blade of Grass Appearance".

**Figure 6b:** Paget tibia - "Blade of Grass Appearance" with an expanded bon.

The short bones of the hands and feet may be involved in all the phases (Figure 7).

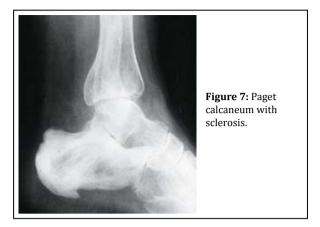

The unusual features of Paget of bone include involvement of mid shaft of femur, tibia and humerus (Figure 8).

Fibula is rarely involved (Figure 9).

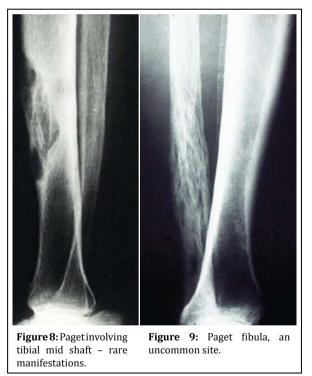

Soft tissue involvement is known. Ankylosis of spine and sacroiliac joints has been descried. When the patient is immobilized the lytic phase of Paget is exaggerated and may advance.

In the differential diagnosis of monostotic Paget only involving the vertebral body may include round cell tumors, metastasis and myeloma. Other benign lesions such as sclerotic hemangioma, tuberous sclerosis and infections may be considered. In the differential diagnosis of polyostotic Paget include metastases, myeloma, lymphoma, hyperphostphatasia, mastocytosis, fluorosis and fibrous dysplasia.

Complications include soft tissue involvement (Figure 10a). Other complications include crystal deposition disease in cartilages, degenerative joint disease, deformities, ankylosis and neoplastic transformation (Figure 10b). Neoplasms such as cementoma, giant cell tumors, osteosarcoma, fibrosarcoma, malignant fibrous histiocytoma and chondrosarcoma in Paget disease have been reported (Figure 11ab). Giant cell tumors are more common in the facial bones affected with Paget.

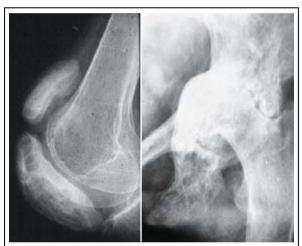

**Figure 10a:** Paget Patella with old avulsion injury with Pagetoid changes in the quadriceps tendon.

Figure 10b: Paget iliac bone with protrusio acetabuli and degenerative changes in hip joint.

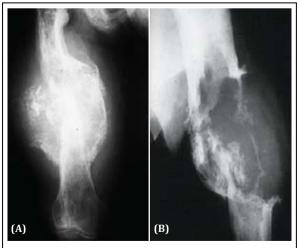

Figure 11ab: Secondary osteosarcoma in Paget of femur.

Metastsis and myeloma may be associated with Paget. Fractures are typically of banana type. Stress fractures occur as well as increment fractures (Figure 12ab).

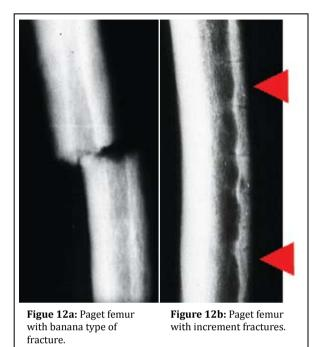

Avulsion injuries of the musculoskeletal junctions are not uncommon. Compression fractures of the vertebral bodies may produce neurological symptoms (Figure 13ab).

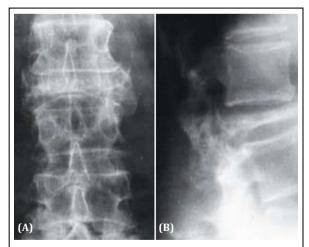

Figure 13ab: Paget spine with compression fracture - wafer vertebra.

Non osseous complications include extramedullary hematopoiesis, congestive heart failure and enlarged kidneys. Cranial nerves and spinal cord may be involved. CT may show cross sectional imaging of the bone (Figure 14ab).

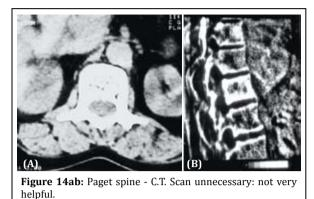

In addition, it will show soft tissue changes as well as early calcifications. CT myelogram may show changes in the spinal cord.

MRI in Paget disease of bone is unnecessary except when the vertebral column is involved, as it may show compression of the spinal cord. MRI findings include marrow fat preservation, decreased signal intensity on short TR/TE and increased signal intensity on long TR/TE. The cortical and trabecular thickening with bowing of the bones as seen in MRI, may indicate early fractures of insufficiency fractures (Figure 15).

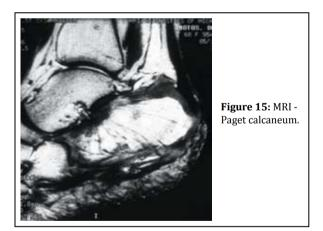

CT may not have much role except to study early calcifications, fractures and early malignancy.

Radionuclide bone scintigraphy is quite useful in knowing the metabolic activity and identifying the number of bones involved. The mechanism involves chemical adsorption, increased vascularity, modeling of bone and bone turn over. The scan findings include intense uptake and diffuse involvement. Anatomical land marks, expansion of bone, deformity are identified. The scan shows clear cut margins and extension to the end of long bones. The intense activity along the ilio pectineal line differentiates Paget from other processes (Figure 16abc).

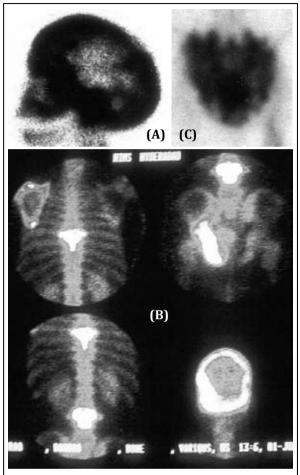

Figure 16a: Technetium 99 isotope scan in Paget skull.

**Figure 16b:** Technetium whole body scan in Paget showing the polyostotic nature. The appearance at iliopectenial line is characteristic.

**Figure 16c:** Technetium 99 scan showing Paget involving sacrum and left acetabulum.

Acknowledgements are due to managements of Osmania General Hospital, Hyderabad and Nizam's Institute of Medical Sciences, Hyderabad.

#### Conclusion

Paget disease is rare in India (you see what you know!). It may involve any part of the skeleton from head to toe. Conventional Radiology is the best mode of investigation. Radiological features and

complications are universal inpatients of any country. Look alikes such as lesions of fibrous dysplasia may mislead one unless careful studies are made. Bone scanning is the final word to find out whether one is dealing with monostotic or polyostotic disease. The exact etiology of Paget is still unknown, although a virus theory has been proposed since inclusion bodies are identified in Giant cell tumors of Paget bone. Complications include deformities, fractures, joint disease and malignant transformation.

# Acknowledgements

Acknowledgements are due to department of Radiology, NIMS and Osmania General Hospital, Hyderabad.

#### References

- 1. Bharadwaj OP. Monostotic Paget's Disease of Bone. J Ind Med Assn. 1964; 43:341-342.
- 2. Donaldson JR, Bond WM et al. Paget's Disease of Bone. Ind Journal of Surgery. 1969; 31:301-303
- Gupta BB, Lamba GS, et al. Paget's Disease of Bone. Ind Jour Radio. 1974; 28:131.
- Kaufman GA, Sundaram M, McDonald DJ. Magnetic resonance imaging in symptomatic Paget's disease. Skeletal Radiol. 1991; 20:413-418.
- 5. Krishna Murthy K, Mansharamani GG, et al. Paget Disease (Case report). Ind Jour. Med Sc. 1972; 26:739.
- Kundu J. Monostotic Paget Disease of Tibia, IJRI. 1985; 39: 121-122.
- 7. Mohan V. Paget's Disease of Bone in india (edi.), The Clinician. 1980; 44:1.
- Pant HC, Sharma SP et al. Osteogenic sarcoma (Paget's), Indian Medical Gazette Vol. C XII, 1978; 193 – 194.
- 9. Ramamurthi, Viswanathan et al. Paget's of Axis of Vertebra. 1957
- 10. Ranga Chari P et al. Paget's Disease of Bone. Ind Jour Ortho. 1975; 9:35.
- Resnick D. Diagnosis of bone and joint disorders (3rd ed.) Vol. 4. Philadelphia, Pa: Saunders. 1995; 1396.
- Schajowicz F, Santini Araujo E, Bernstein M. Sarcoma complicating Paget's disease of bone: a clinicopathological study of 62 cases. Bone and Joint Surg Br 1983; 65:299-307.
- 13. Shah HR, Patwa PC, et al. Paget's Disease of Calcaneum (Letter to Editor), IJRI. 1994; 4:3: 179-180.
- 14. Shanmuga Sundaram TK. Paget's Disease. Ind J Ortho. 1970; pp.85.
- 15. Siris ED, et al. Paget's disease of bone. In: Favus MJ, eds. Primer on metabolic bone diseases and disorders of mineral metabolism (3rd ed.). Philadelphia, Pa: Lippincot.
- 16. Stacy E. Smith et al. Radiologic Spectrum of Paget Disease of Bone and Its Complications with Pathologic Correlation from the Archives of the AFIP. Radiographics. 2002; 22:1191-1216.
- 17. Subbarao Kakarla, Paget Disease, CME Proceedings, Medwin Hospitals, 1994; pp.65-63.

- Subramanian MV, Subbarao K et al. Paget's Disease of Bone. Ind Journal of Radiology 1972; 26:63.
- Virender Mohan, Gupta SK et al. Paget's Disease of Done. IJRI. 1986; 40:39-43.
- Vyagreswarudu C, Paget's Disease: a case report. Ind Jour Surg. 1953; 15:239.