

## 30-years-old male developed lesions

What is this condition?

What is the sign to be elicited?

What is the severity of illness score and describe?



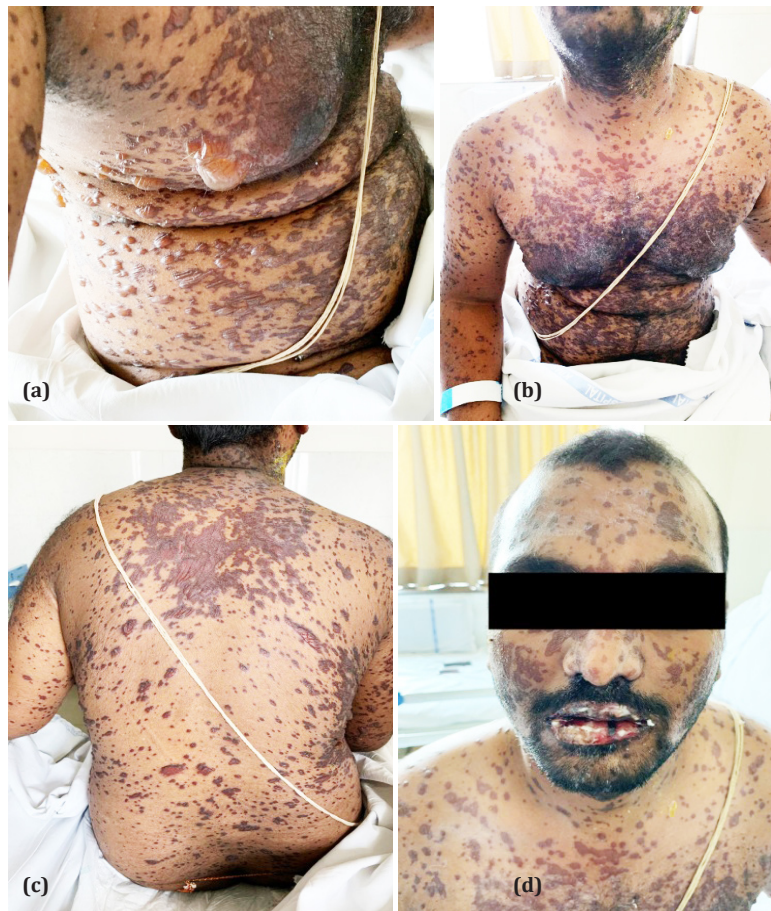

**Figure a,b,c,d:** 30-year-old male consulted orthopaedician for joint pains and he was given allopurinol. Patient developed these lesions within 2 days of medication.

**\*Corresponding author:** Dr. Anand Kumar Vaggu, Department of Dermatology, Krishna Institute of Medical Sciences, Minister Road, Secunderabad-500003, Telangana, India. Email: [anand2derma@gmail.com](mailto:anand2derma@gmail.com)

**Citation:** Vaggu AK. Medical quiz: 30-years-old male developed lesions -Images. J Med Sci Res. 2019; 7(1):22.

\*Answers will be published in next issue (April-June 2019) of the Journal of Medical and Scientific Research